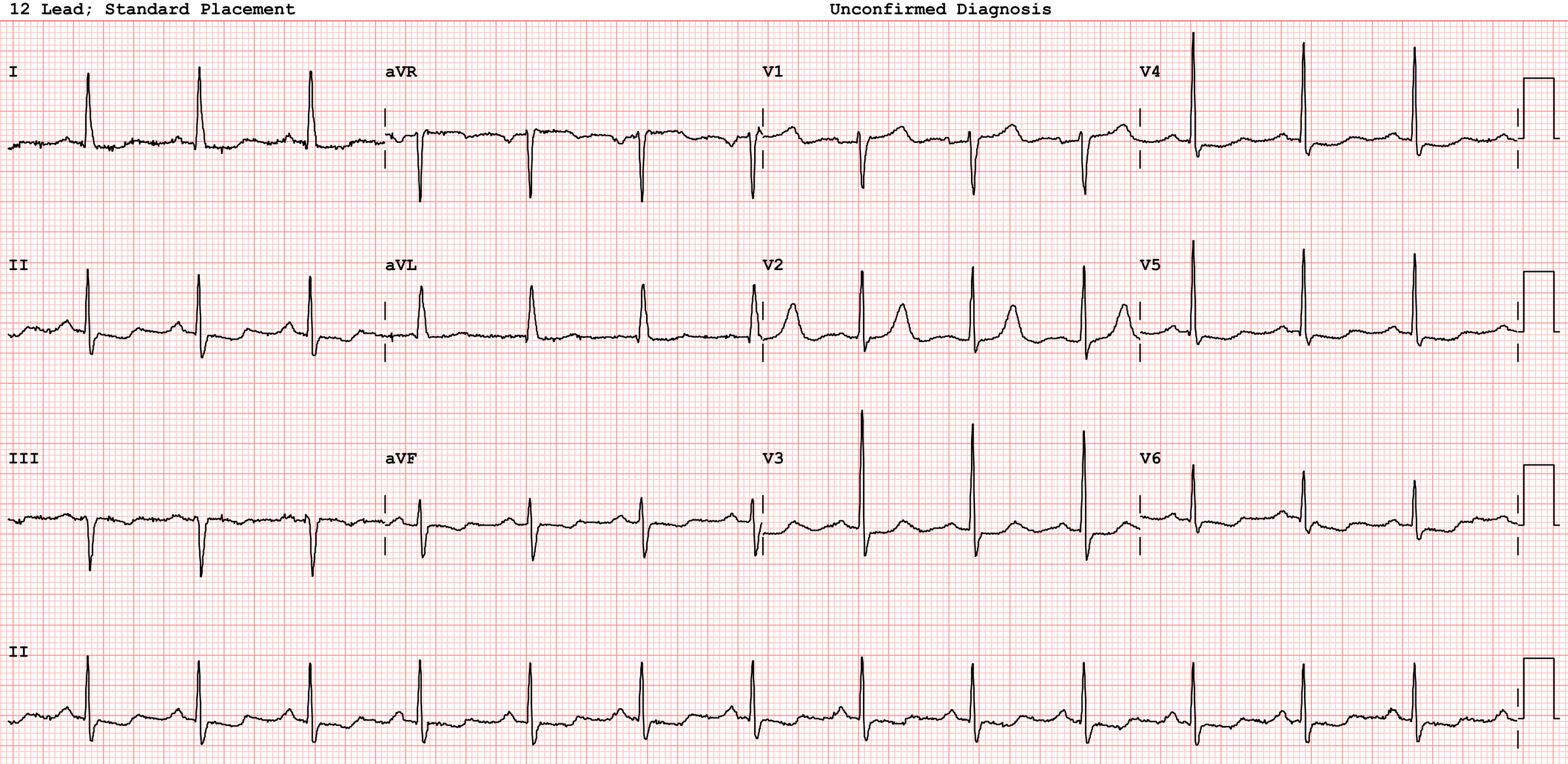
BOINE NARSAMMA 10/10/2020 12:21:37

60 Years Female SRINIVASA HEART CENTRE,HNK,WGL.

Rate	82	. SINUS RHYTHM.....normal P axis, V-rate 50- 99
RR	732	. BORDERLINE LEFT AXIS DEVIATION.....QRS axis (-15,-29)
PR	163	. POSTERIOR INFARCT, OLD.....prom R T, V1-V3 or Q >40mS, V7-V9
QRSD	103	. NONSPECIFIC REPOL ABNORMALITY, DIFFUSE LEADS.....ST dep, T flat/neg, ant/lat/inf
QT	375	
QTcB	438	
QTcF	416	
--AXIS--		
P	57	
QRS	-17	
T	232	

- ABNORMAL ECG -

12 Lead; Standard Placement Unconfirmed Diagnosis



Device: Speed: 25 mm/sec Limb: 10 mm/mV Chest: 10.0 mm/mV F 60~ 0.15-150 Hz 100B CL P?